# 行政院國家科學委員會補助專題研究計畫成果報告

※※※※※※※※※※※※※※※※※※※※※※※※
利用增強磁振造影比較冰凍肩期別的組織變化對於復健療程計劃之效益
※ Efficacy of treatment planning and prognosis of frozen shoulder:
※ Dynamic enhanced MRI assessment
※ ※※※※※※※※※※※※※※※※※※※※※※

計畫類別: ☑ 個別型計畫 □整合型計畫 計畫編號:NSC 90-2314-B-038-031-執行期間: 90 年 8 月 1 日至 91 年 7 月 31 日

計畫主持人:陳榮邦 共同主持人:陳適卿

執行單位:台北醫學大學

連絡電話:02-2930-7930 分機:1300 E-mail:wingchan@tmu.edu.tw

本成果報告包括以下應繳交之附件:

□赴國外出差或研習心得報告一份

□赴大陸地區出差或研習心得報告一份

出席國際學術會議心得報告及發表之論文各一份

□國際合作研究計畫國外研究報告書一份

# 中華民國 91 年 10 月 31 日

### 中文摘要

我們嘗試使用非侵入性的檢查--動態增強 顯影之磁振造影(MRI)來觀察急性期與慢 性期粘連性囊炎的影像變化,並與復健療 效做比較分析。本研究前瞻性的蒐集 30 位評估為粘連性囊炎之患者,動態掃描使 用 T1 加權序列並加上脂肪去除參數,每張 掃描7秒,間隔1秒,並使用 0.2cc/kg 的 gadopentate dimeglumine 以每秒 1.5cc 的 速度經注射器注入患側的上肢靜脈,連續 掃描約7分鐘,成像後測量最大顯影與顯 影速度(rate)並作分析。其中剔除因成像技 術失誤的5名病患,最後包括18名病患 患有滑膜囊炎和7名無症狀受檢者。結果 顯示動態增強顯影的 MRI 成像對於炎性 變化應該有較快速(正常 vs.異常, 0.48) 與最大顯影(正常 vs.異常 62%)的效果 (p<0.05)。我們初步結論動態的增強顯影 MRI有助於了解粘連性囊炎急、慢性期的 病理過程,並可能用來代替侵入性的關節 囊攝影檢查,進一步提供治療前的評估。 另外,侵入性的關節囊擴張術療程可能較 短,但療效則有待探討。

**關鍵詞:**冰凍扇、粘連性囊炎、磁振造影、 關節囊攝影

#### Abstract

We prospectively evaluated 30 subjects dynamic contrast-enhanced MR with imaging in assessment of adhesive capsulitis with clinical correlation. Of these 30, five were excluded due to technical failure during the MR examinations. Finally, 18 patients with adhesive capsulitis (18 shoulders) and 7 asymptomatic shoulders were recruited. Dynamic contrast-enhanced MR imaging was obtained at oblique coronal plane. A FAT-SAT T1-weighted sequence (TR=150msec, TE=15msec) was acquired at 7-sec scanning (including 1-sec interval) for 7 minutes after bolus injection of 0.2cc/kg of gadopentate dimeglumine. greatest differences of The peak enhancement as measured in the axillary capsule were higher in the symptomatic shoulder with adhesive capsulitis than that in the asymptomatic shoulder (avearge difference 62%). Time to peak enhancement were 322sec after bolus injection of gadopentate dimeglumine. Their difference in slopes of enhancement was 0.48 (% signal increase per second) with the slope of the diseased shoulder higher than that of the controls. Their differences in both of the peak and slope of enhancement reached statistic significant (P < 0.05). We conclude dynamic contrast-enhanced that MR imaging can be helpful in assessing and monitoring shoulder adhesive capsulitis.

**Keywords** : Frozen shoulder, Adhesive capsulitis, MR imaging, Arthrography

# PRELIMINARY RESULTS OF THIS GRANT

#### Background

Adhesive capsulitis (frozen shoulder) is the main cause of shoulder pain and dysfunction in middle and elderly populations. The natural history includes three stages: In preadhesive stage, there is edematous fibrinous pannus over the synovium; in stage II, there is a proliferation of synovium and early adhesive synovitis; in stage III, maturation with loss of axillary fold and synovitis subsides; in stage IV, adhesives are fully mature and markedly restrictive. In general, double-contrast arthrography is the definite test for diagnosis adhesive capsulitis. Joint capacity, of normally 14cc or greater, is usually less than 10cc in adhesive capsulitis. Physical therapy commonly employed for treatment. is However, it may not show early stage of the disease and it may not be an optimal test in monitoring treatment for its invasive procedure.

#### Purpose

To investigate a noninvasive diagnostic test, we attempt to employ dynamic contrast-enhanced MR imaging in assessment of adhesive capsulitis with clinical correlation.

# **Patients and Methods**

#### <u>Patients</u>

We prospectively studied 23 patients with clinical suspicious shoulder adhesive capsulitis. Patients' inclusion criteria were as follows: i) history of shoulder pain and stiffness for more than one month; ii) no previous surgery or intervention procedures of the affected shoulder joint; iii) shoulder pain elicited at terminal range in all planes of shoulder motion; iv) the range of motion (ROM) limited to flexion of < 140 degree, abduction of < 120 degree, internal rotation of < 70 degree, and external rotation of < 50degree. Patients co-exited with rotator cuff tears were excluded. Of these 23, five patients were excluded due to some technical problems during MR examinations. Finally, a total of 18 patients with adhesive capsulitis documented were recruited. We also evaluated 7 asymptomatic volunteers who received the same techniques for MR studies.

All patients (n=18) were treated non-invasively by physical modality and exercise intervension. In addition, five patients with adhesive capsulitis received aggressive treatment by arthrographic injection. These five patients were part of our ongoing longitudinal study. All patients will begin physical therapy and weekly follow-up by the same physiatrist with the same measurable parameters.

# <u>MR Imaging</u>

MR imaging was performed with use of shoulder surface coil. After rountine spin-echo MR imaging in three planes, dynamic contrast-enhanced MR imaging was obtained at oblique coronal plane. A FAT-SAT T1-weighted sequence (TR=150msec, TE=15msec) was acquired at 7-sec scanning (including 1-sec interval) for 7 minutes after bolus injection of 0.2cc/kg of gadopentate dimeglumine. The rate of injection was 1.5cc/sec via a 21-G catheter in an antecubital vein. Other imaging parameters included 15-cm field-of-view, 5-mm slice thickness, 1-mm interval, 128x256 matrix, and 5 NEX. Shoulder arthrography was performed as a gold standard in selective cases. The diagnosis of adhesive capsulitis was established when a) joint capacity less than 10cc, b) diminished axillary reccess, and c) tightness or irregularity of capsular margin.

# <u>Data Analysis</u>

Quantitative analysis was performed on each set of MR images of each patient. One operator consistently measured SI at the axillary recess. Subsequently, the SI before contrast injection (SI prior), the time lapse between the start of contrast injection and the point of maximum SI increase (T max), and the SI at T max (SI max) were determined. The percentage of peak enhancement was calculated as follows: SI increase = (SI max - SI prior) x 100 / SI The rate of enhancement was prior. calculated as percentage of increase of SI over baseline value SI prior per minute as follows: Slope = (SI max – SI prior) x 100 / (SI max x T max). Differences in peak and rate of enhancements between symptomatic asymptomatic shoulders of each and region-of-interest were compared.

# Results

A progressive increase in percentage of peak enhancement was observed in the symptomatic axillary capsule. The greatest of peak enhancement differences as measured in the axillary capsule were higher in the symptomatic shoulder with adhesive capsulitis than that in the asymptomatic shoulder (avearge difference 62%). Time to peak enhancement were 322sec after bolus injection of gadopentate dimeglumine. Their difference in slopes of enhancement was 0.48 (% signal increase per second) with the slope of the diseased shoulder higher than that of the controls. Their differences in both of the peak and slope of enhancement reached statistic significant (P < 0.05).

In follow-up 4 patients who were treated by conservative therapy revealed

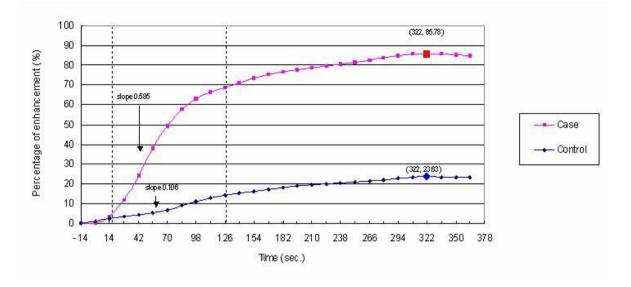

**Figure**: Time-intensity curve shows differences of slope and peak of enhancement between diseased (pink, n=18) and control (blue, n=7) shoulders.

good respond in 3 patients and poor in one patient. For the five patients treated with aggressive arthrographic expansion of joint capsule, four of them had a good outcome.

#### Discussion

Adhesive capsulitis is an insidious painful condition of the shoulder characterized by progressive loss of range of suggested motion. Neviaser that an inflammatory reaction in the capsule and the synovium leads to adhesions, particularly in the axillary fold. At surgery, he observed a generalized capsular thickening and diminished joint fluid. Histologically, no synovial cell proliferation was noted. Instead, subsequent investigators saw fibroblast proliferation.

Radiographically, double contrast shoulder arthrographic features document the diminished joint capacity to less than 10ml as compared to normal joint of 14ml. The axillary fold can be obliterated by the adhesions, and evidence of irregularity of the capsular/synovium appearance. ON MR imaging, Emig et al. observed that the joint capsule and synovium thickness greater than 4mm in patients with adhesive capsulitis (specificity, 95%: sensitivity. 70%). However, they found that the volume of articular fluid seen on MR images was not significantly diminished in their patients.

Manton et al used MR arthrography in the diagnosis of adhesive capsulitis with negative results. Comparing to their control subjects, they concluded that capsular/synovial thickness (P > 0.05), static fluid volume (P > 0.05), and the presence of corrugation (P < 0.05) were inconclusive as MR arthrographic signs for distinguishing shoulders with adhesive capsulitis.

We explore the use of dynamic contrast enhanced MR imaging to probe the hemodynamic change of the synovium in patients with adhesive capsulitis as compared to normal subjects. Initial results of our study revealed that the values of peak and slope of enhancement were far greater than those in control subjects, indicating an increased blood perfusion to the synovium in the adhesions. Histologically, Hannafin et al described three stages of the disease. In stage 1, the majority of motion loss of the patients is secondary to painful synovitis, rather than a true capsular contration. Arthroscopic examination reveals а hypertropic vascular synovitis that coats the entire capsular linning. Biopsy specimens rare inflammatory infiltrates. show а hypervascular synovitis and normal underlying capsular morphologic characteristics. In stage 2, a loss of capsular volume and a response to the painful

synovitis are noted. Histologically, there is notable for a hypervascular synovitis with perivascular scar formation and capsular fibroplasias with deposition of disorganized fibrils and hypercellular collagen a appearance. No inflammatory infiltrates have been reported in stage 2. Stage 3 reflects painful stiffness of the shoulder and significant loss of range of motion. A filmy synovial layer is visible with patches of synovial thickening without hypervascularity. Capsule biopsy reveals a dense, hypercellular collagenous tissue.

#### **Study Limitations**

Certain study limitations should be acknowledged. First, we made no comparison of patients with adhesive capsulitis with other abnormalities of the shoulders that could potentially thicken the capsule and synovium, such as rheumatoid arthritis or rotator cuff pathology. Second, we did not perform arthrography in all cases that might lack of a gold standard in this study.

#### Conclusion

Dynamic Contrast-Enhanced MR imaging can be helpful in assessing and monitoring shoulder adhesive capsulitis. In particular, the dynamic technique also can give benefit in screening patients with histological acute, inflammed joint capsule which can be effectively treated by conventional or possibly more aggressive procedures.

# References

- 1.Neviaser JS. Arthrography of the shoulder joint. J Bone Joint Surg 1962; 11:1321-30.
- 2.Neviaser JS. Adhesive capsulitis and the stiff and painful shoulder. Orthop Clin North Am 1980; 11:327-33.
- 3.Reeves B. Arthrographic changes in frozen and post-traumatic stiff shoulder. Proc Soc Med 1966;59:827-30.
- 4.Mao C-Y, Jaw W-C, Cheng H-C. Frozen Shoulder: Correlation Between the Response to Physical Therapy and Follow-UP Shoulder Arthrography. Arch

phys Med Rehabil 1997;78:857-59

- 5.Emig EW. Karasick D. Adhesive Capsulitis of the Shoulder: MR Diagnosis. AJR 1995; 164:1457-59.
- 6.Neviaser JS. Adhesive capsulitis. Orthop Clin North Am 1987;18:439-43.
- 7.Wadsworth CT. Frozen shoulder. Phys Ther 1986; 66:1878-83.
- 8.Manton GL, Schweitzer ME, Weishaupt D, Karasick D. Utility of MR arthrography in the diagnosis of adhesive capsulitis. Skeletal Radiol 2001;30:326-330.
- 9.Hannafin JA, DiCarlo EF, Wickiewicz TL, Warren RF. Adhesive caosulitis: Capsular fibroplasias of the glenohumeral joint. J Shoulder Elbow Surg 1994;3 (Suppl):5 (abstract)

### SCIENTIFIC DIFFICULTIES DURING THE RESEARCH PERIOD

It was difficult to collect asymptomatic volunteers who were willing to receive injection of gadolinuium contrast medium in this preliminary MR study. Similarly, it seemed to be difficult to obtain data from the contra-lateral unaffected shoulder since the dynamic study of both shoulders was unable to be performed simultaneously. These limitations can be solved by further longitudinal study of the affected shoulder in patients with adhesive capsulitis.